



**Figures 8.4j and 8.4k.** Six months postoperatively.



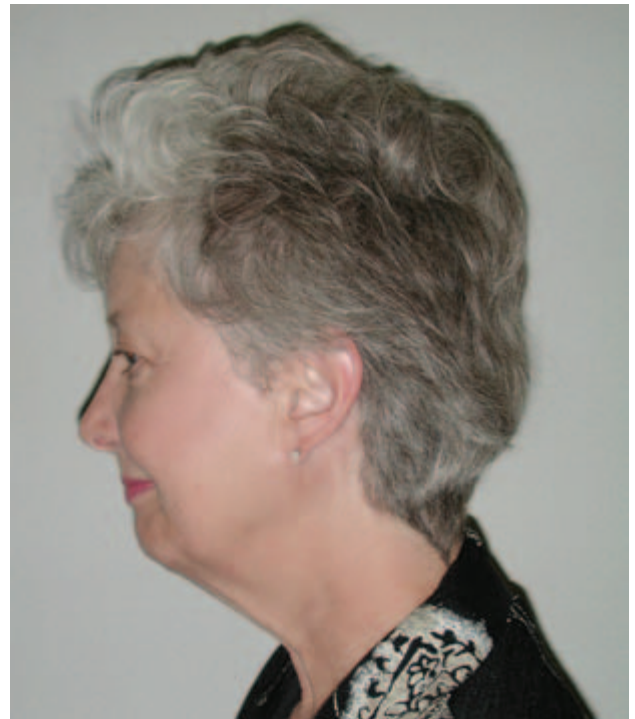

**Figures 8.5a and 8.5b.** Preoperative facial views of patient with left parotid pleomorphic adenoma. Patient requests bilateral face lift at the same time as parotidectomy.