



b **Figures 6.9a and 6.9b. Continued**



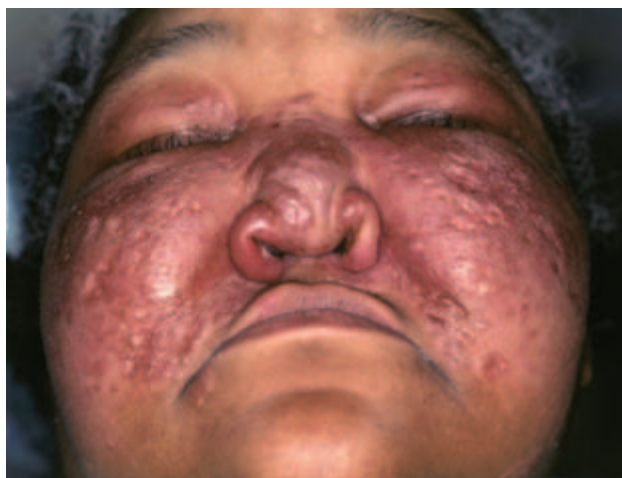

Figure 6.10. Severe nasal cartilage involvement by sarcoidosis in this elderly woman. (Image courtesy of Dr. James Sciubba.)



Figure 6.11. Bilateral parotid enlargement in a 50-year-old black woman (left > right) with a known history of sarcoidosis. (Image courtesy of Dr. James Sciubba.)