



Figures 4.13g and 4.13h. The specimen from the right parotid gland (g) and the left parotid gland (h) showed typical gross signs of lymphoepithelial cysts.



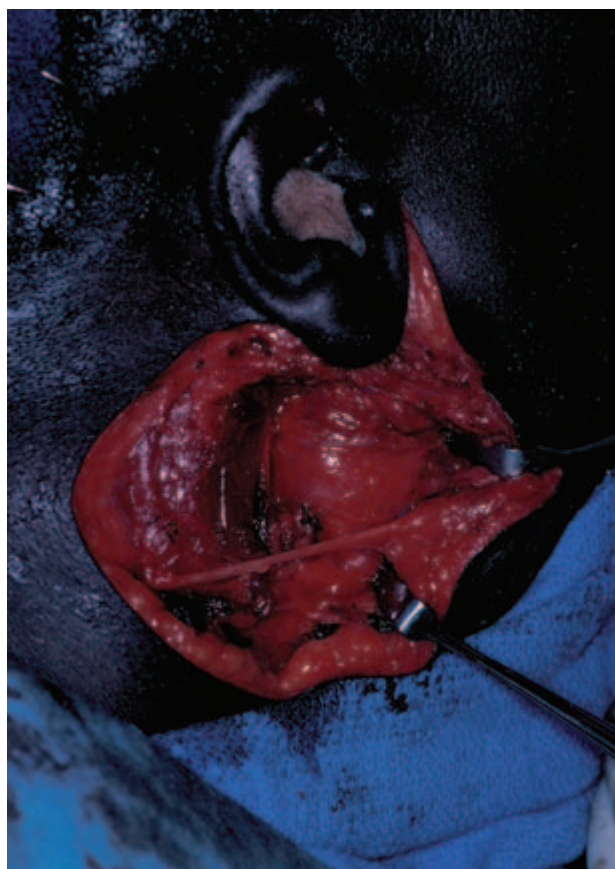

Figure 4.13i. The resultant right parotid tissue bed is noted.